

EXAMPLE

SIMPLE TRANSVERSE ADOLESCENT



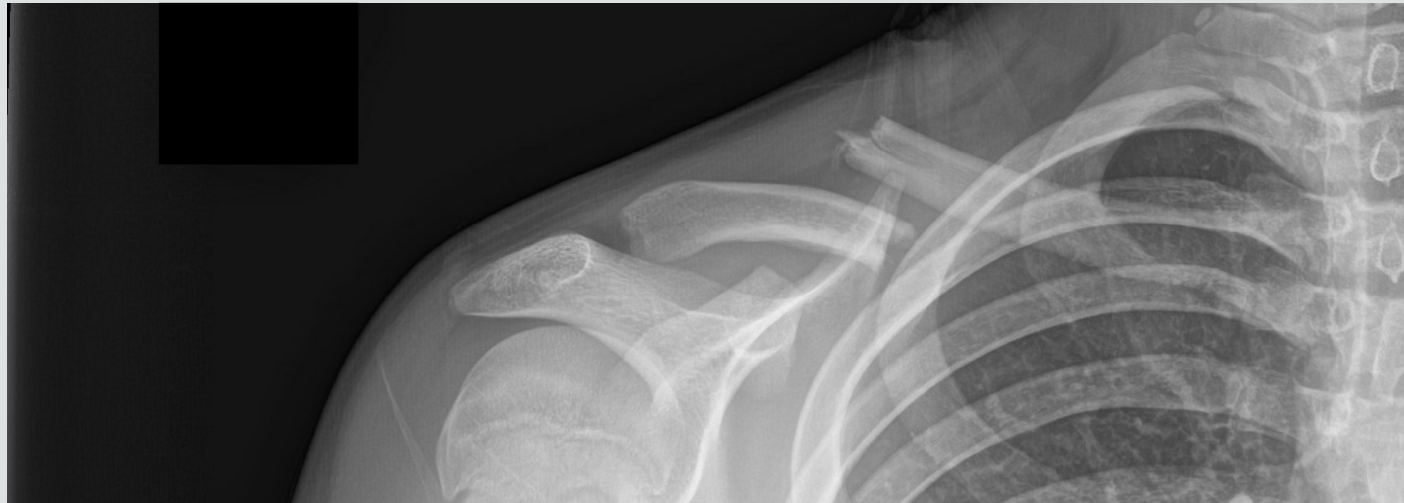

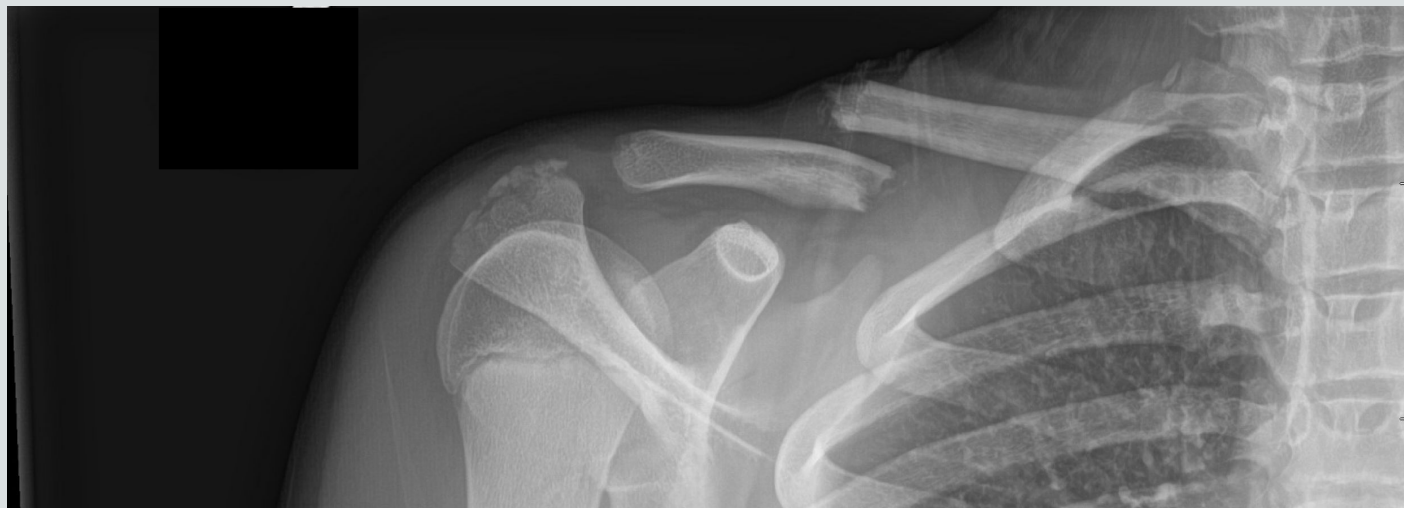

EXAMPLE

SIMPLE TRANSVERSE ADOLESCENT



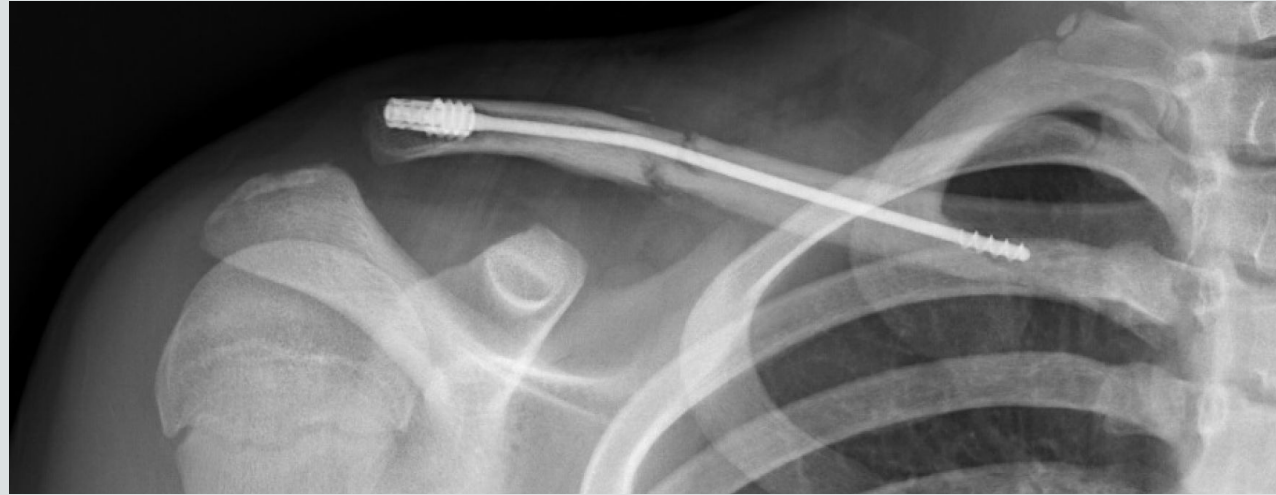

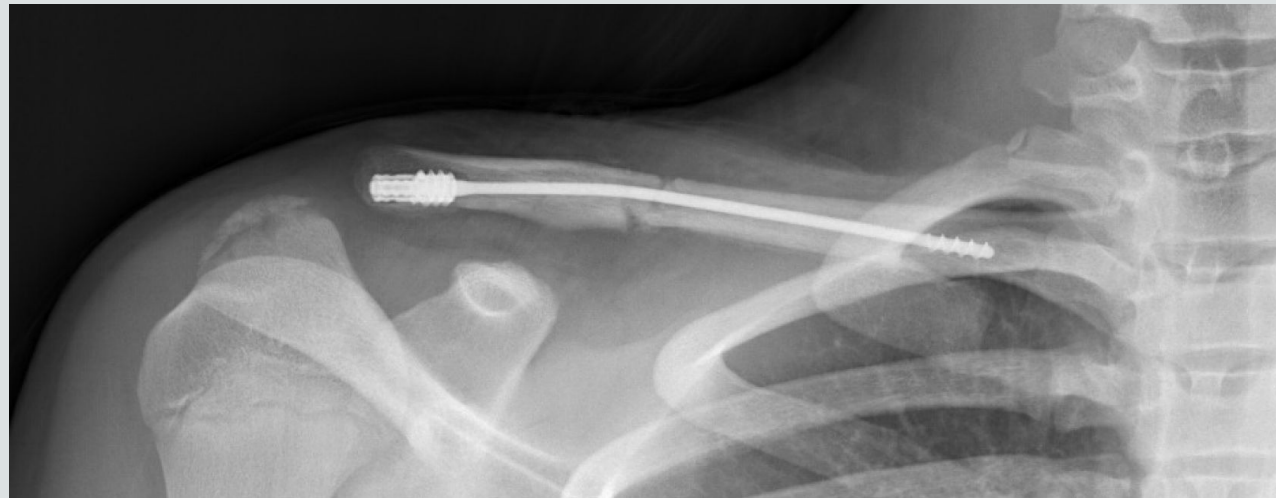

EXAMPLE COMMINUTED LARGE BUTTERFLY FRAGMENT



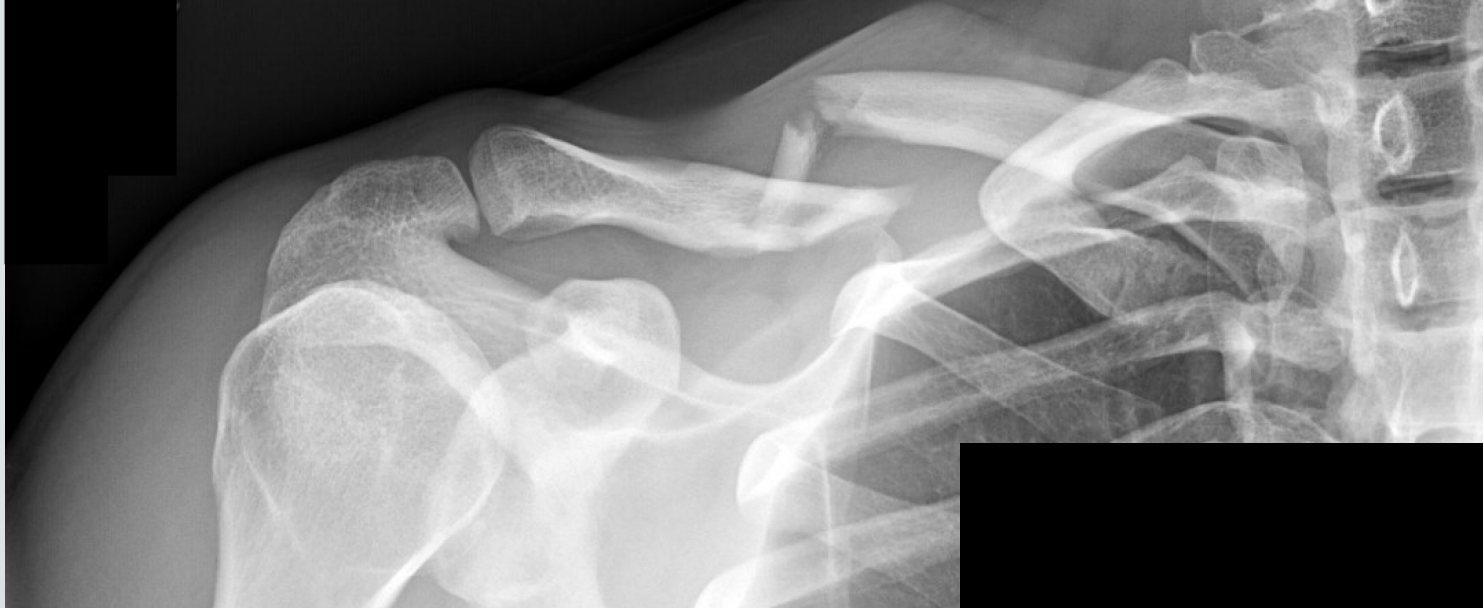

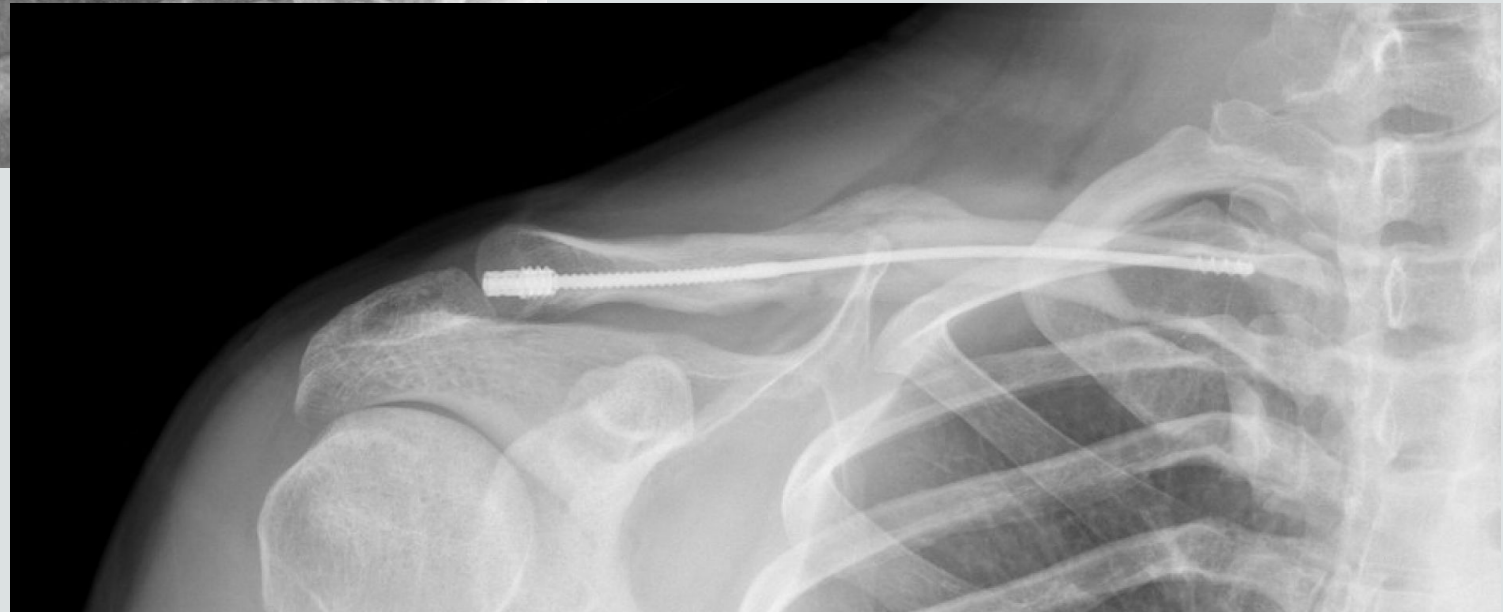

EXAMPLE

LATERAL COMMINUTED MIDSHAFT CLAVICLE FRACTURE

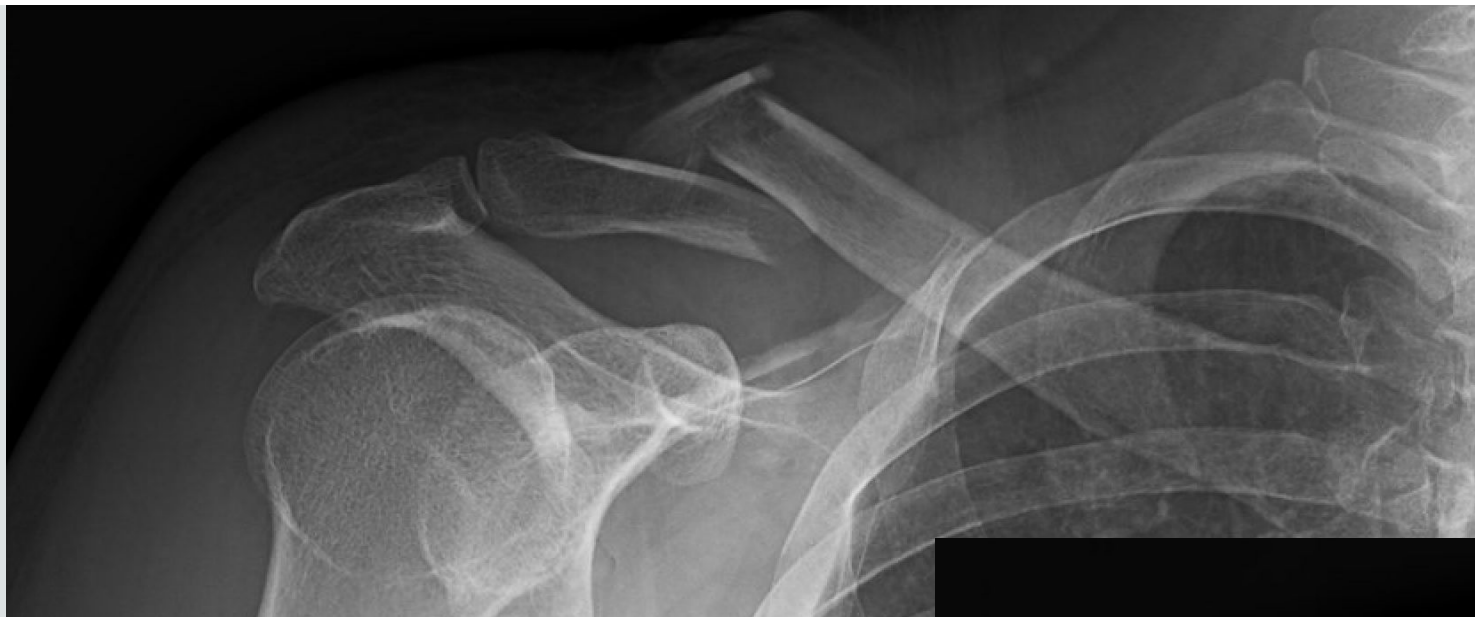

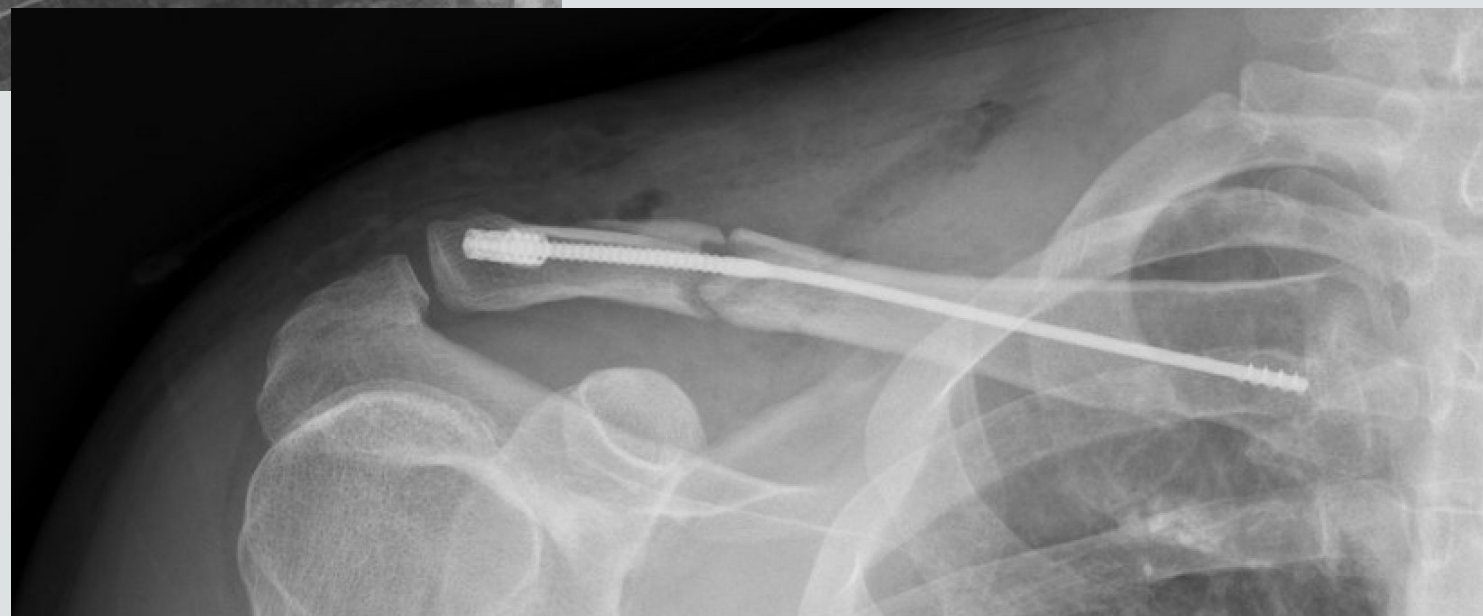

EXAMPLE WITH BUTTERFLY FRAGMENT



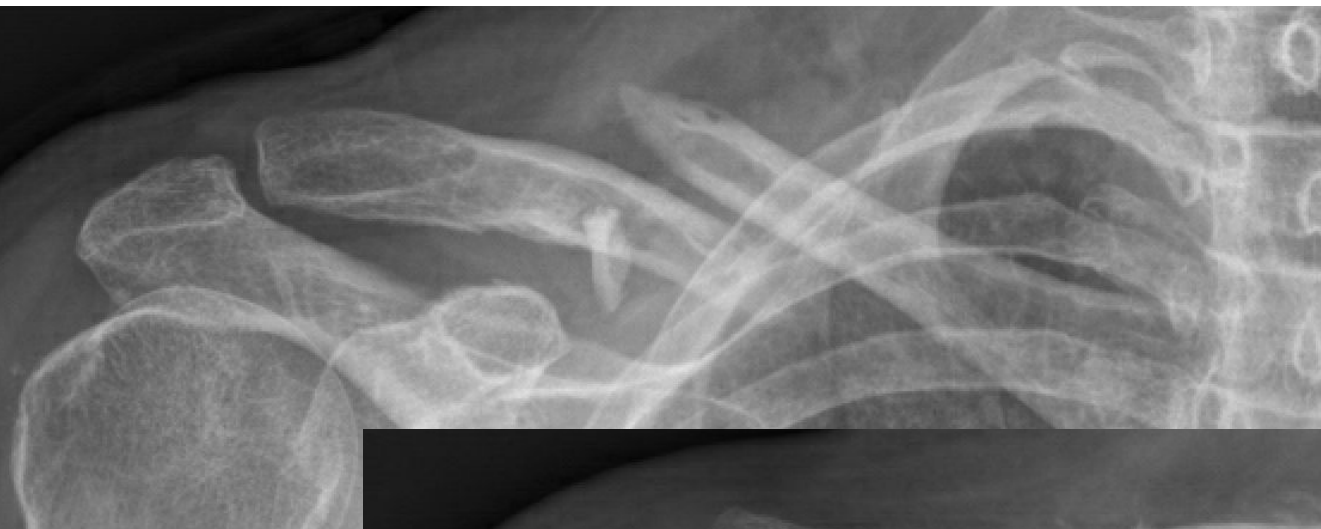

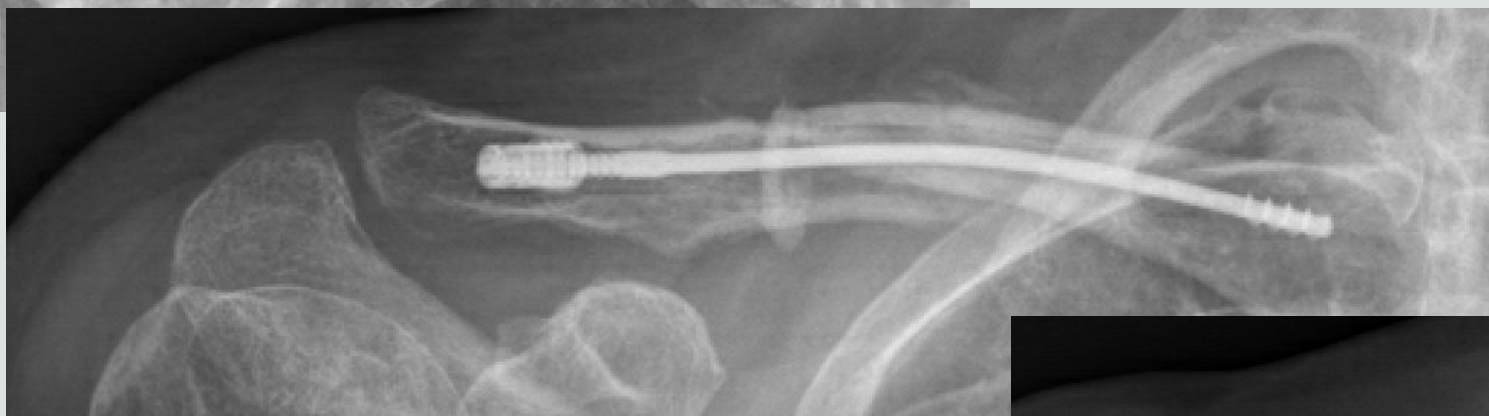

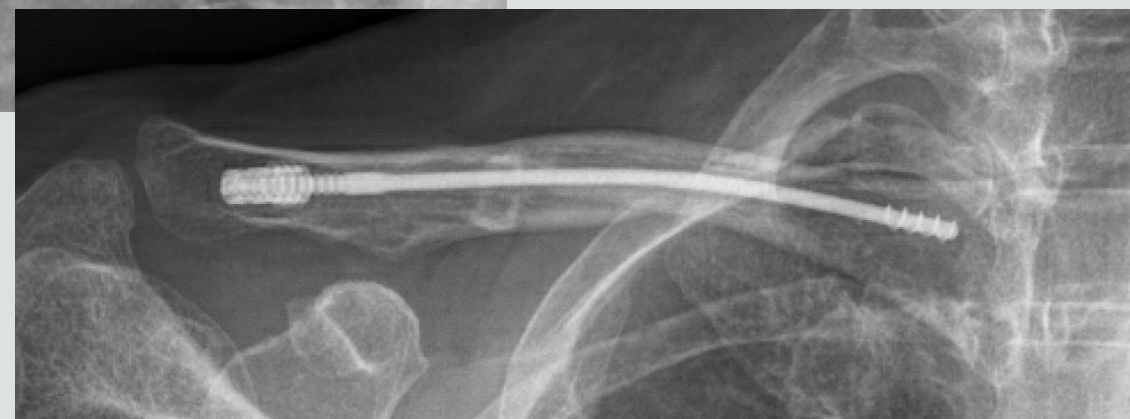

EXAMPLE

SIMPLE TRANSVERSE ADOLESCENT



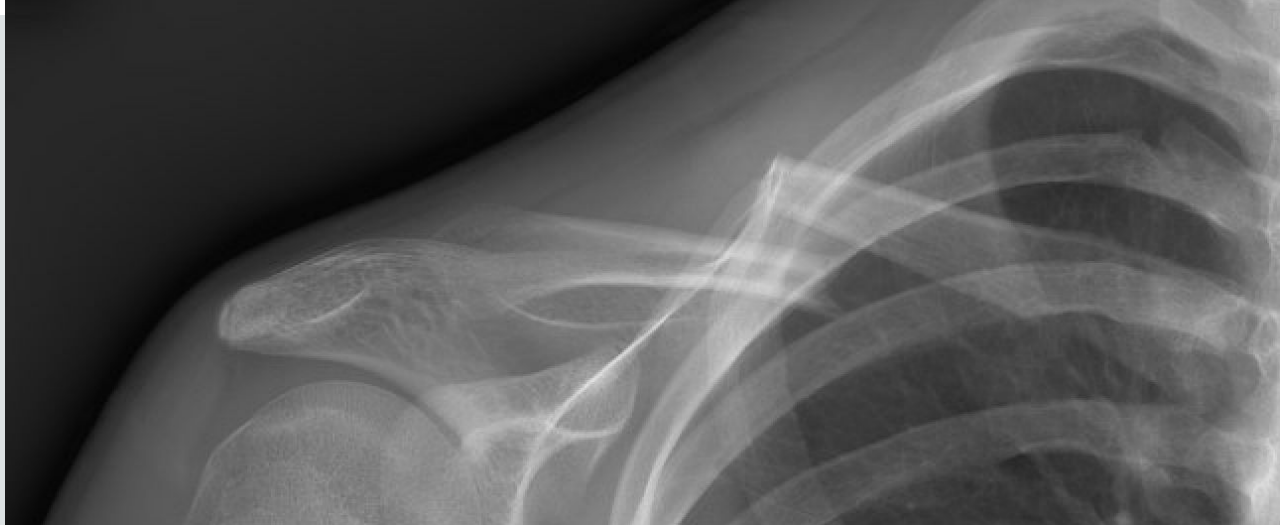

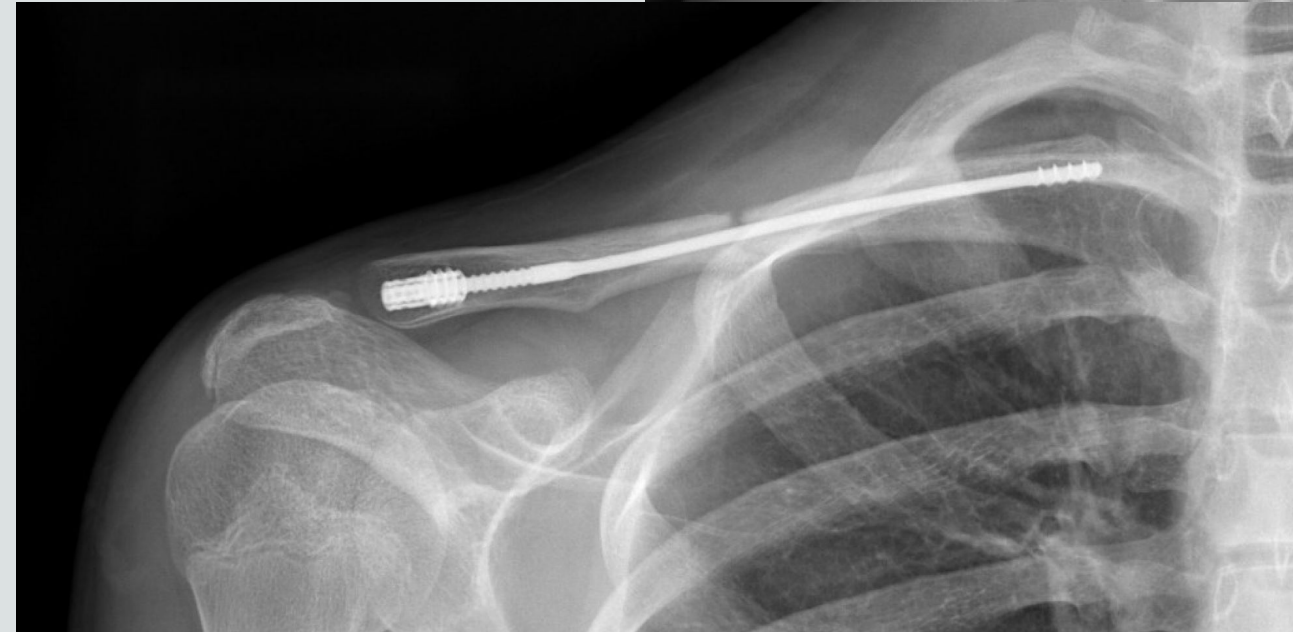

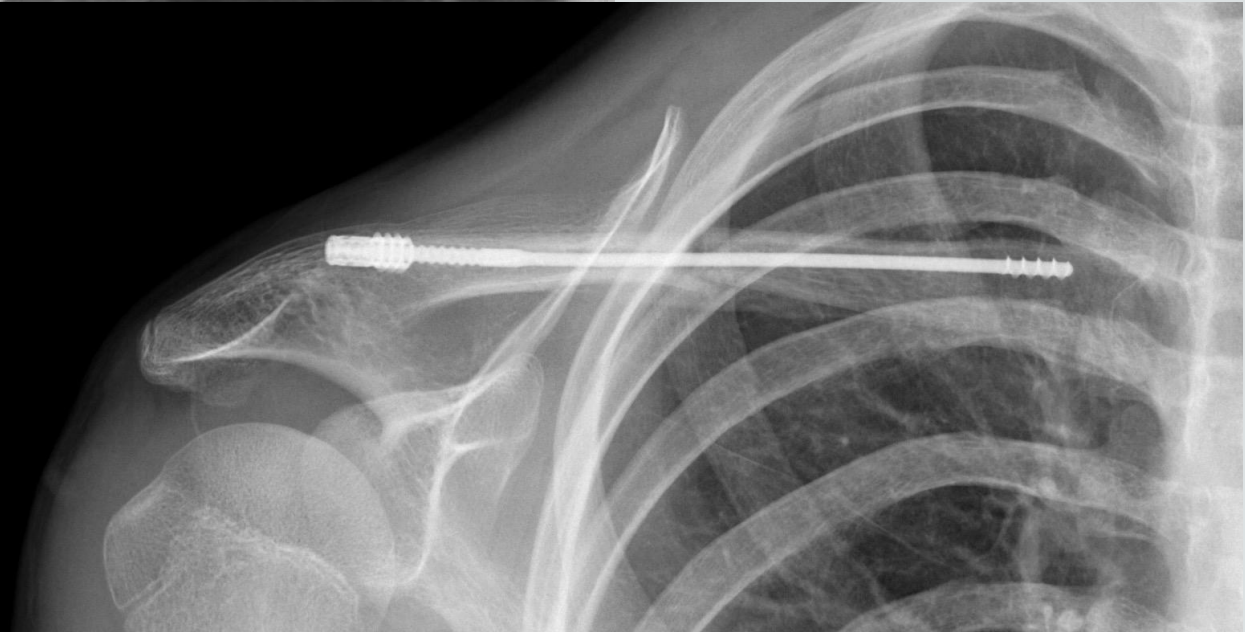

EXAMPLE

SIMPLE TRANSVERSE ADULT



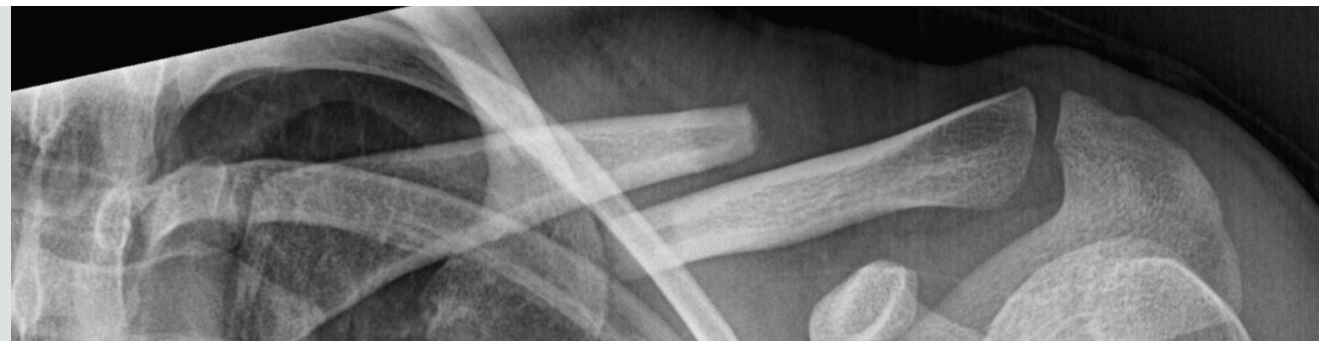

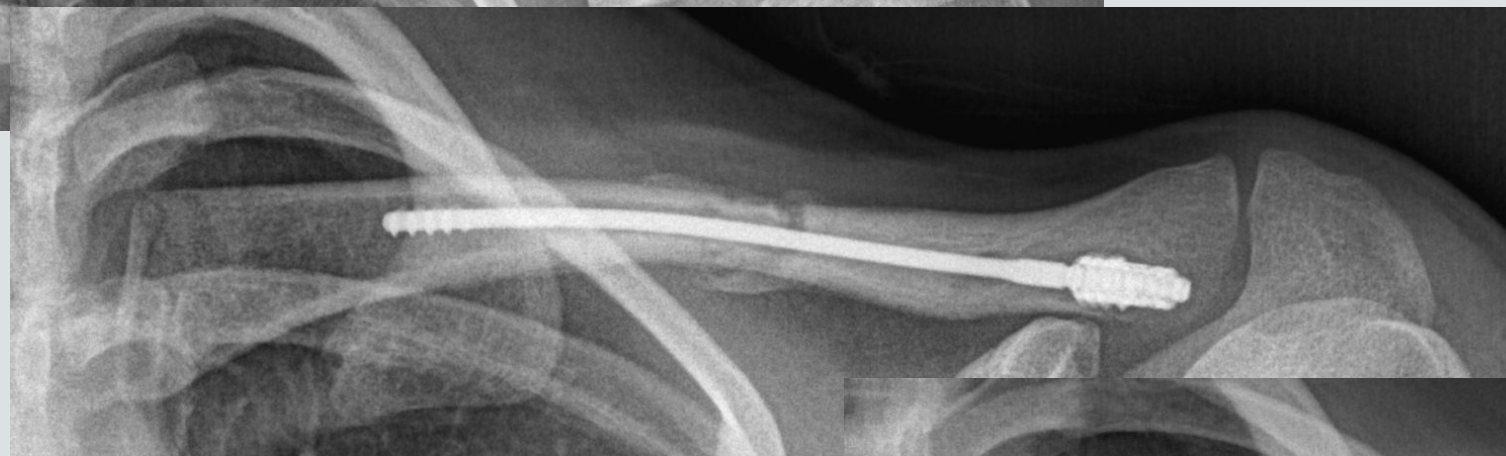

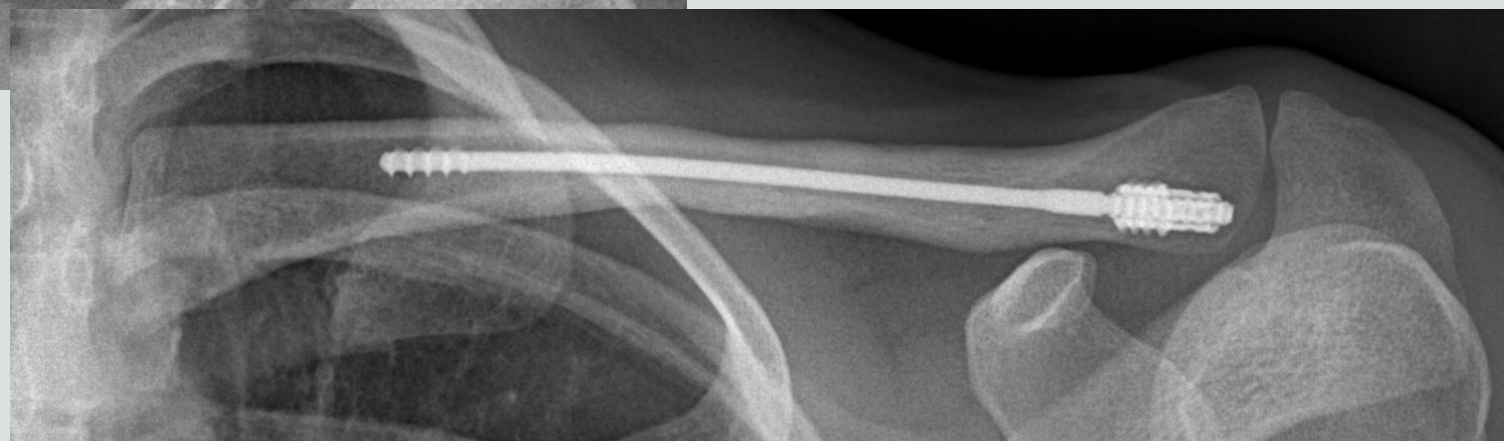

EXAMPLE

COMMINUTED LARGE BUTTERFLY FRAGMENT



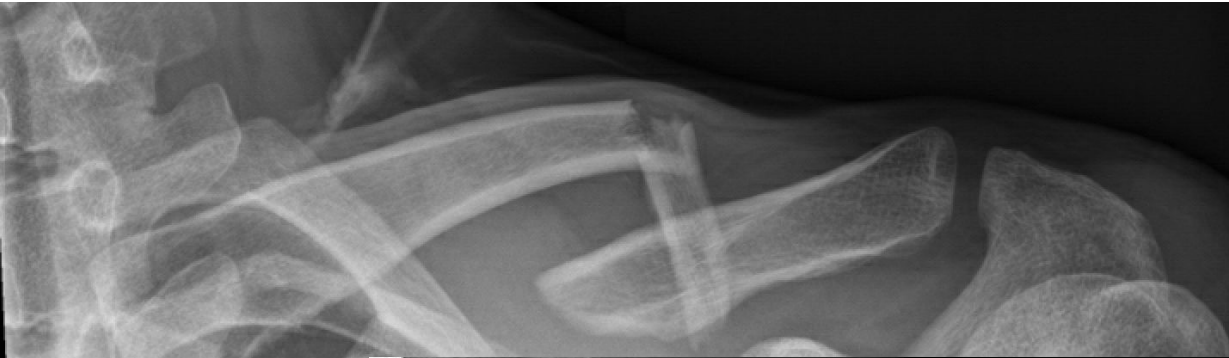

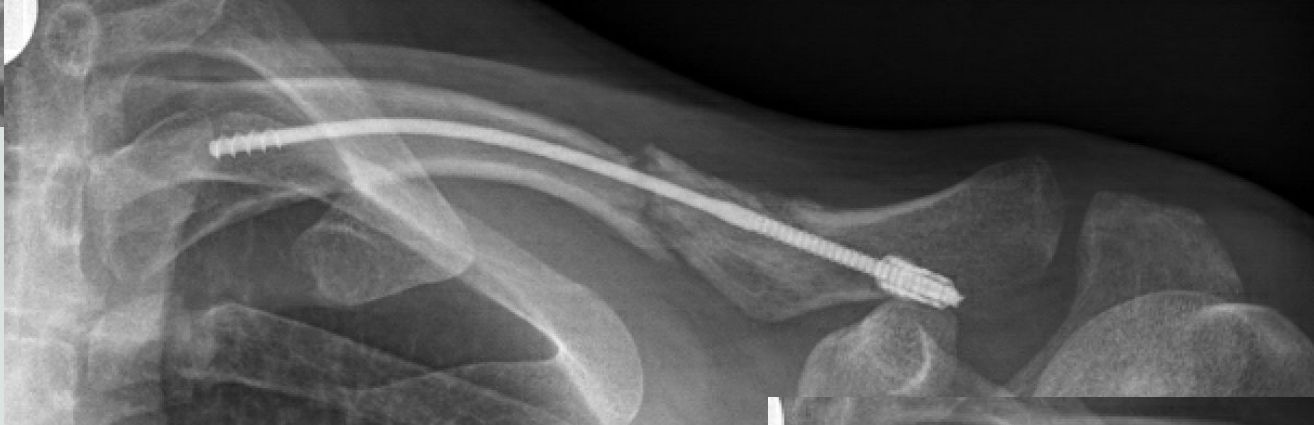

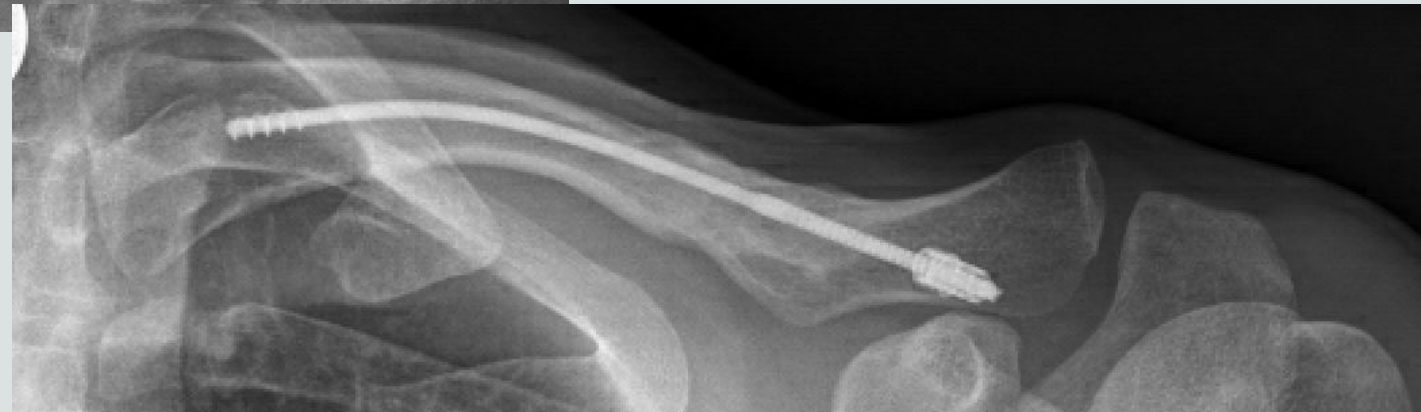

EXAMPLE **SEVERELY COMMINUTED**



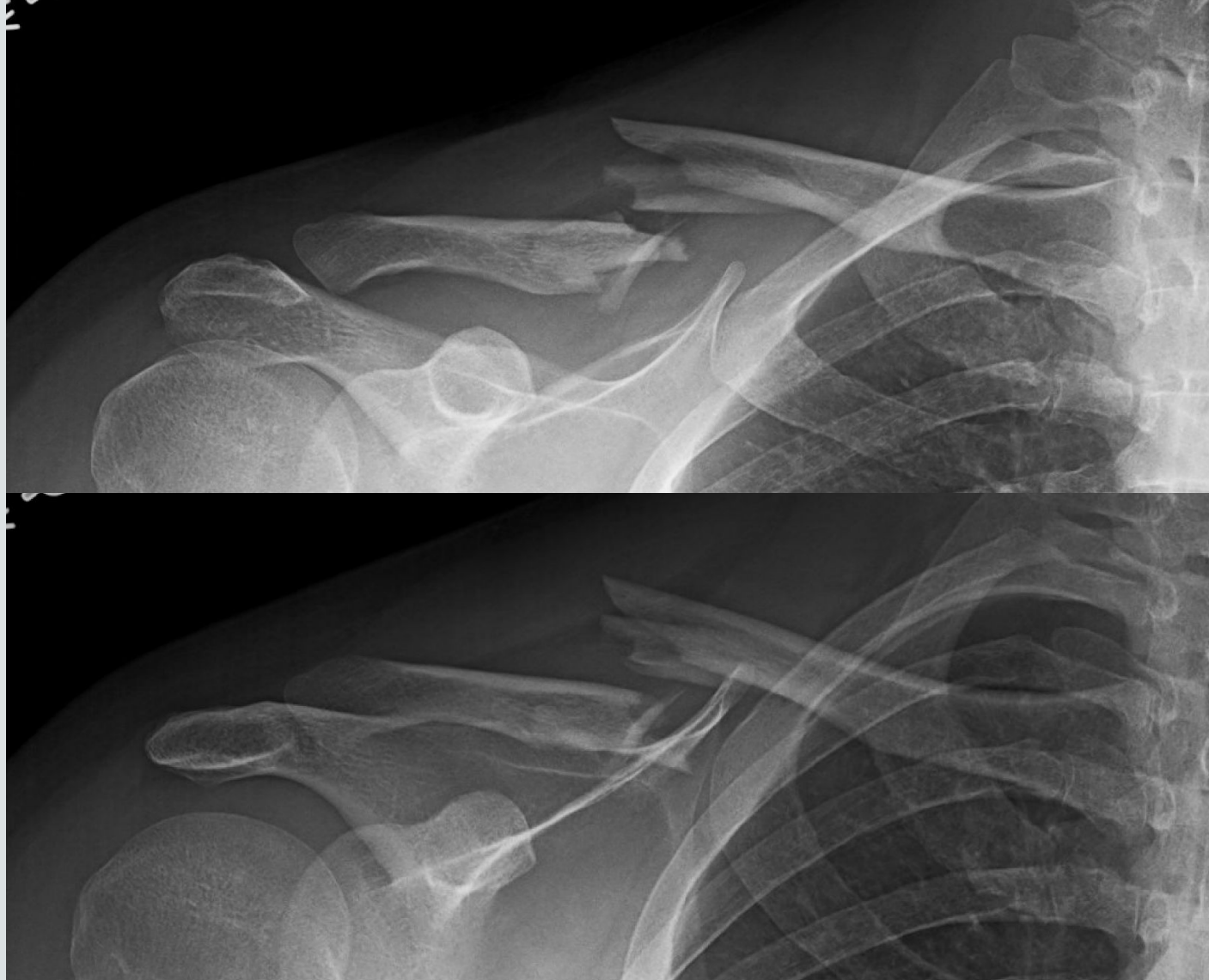

EXAMPLE SEVERELY COMMINUTED



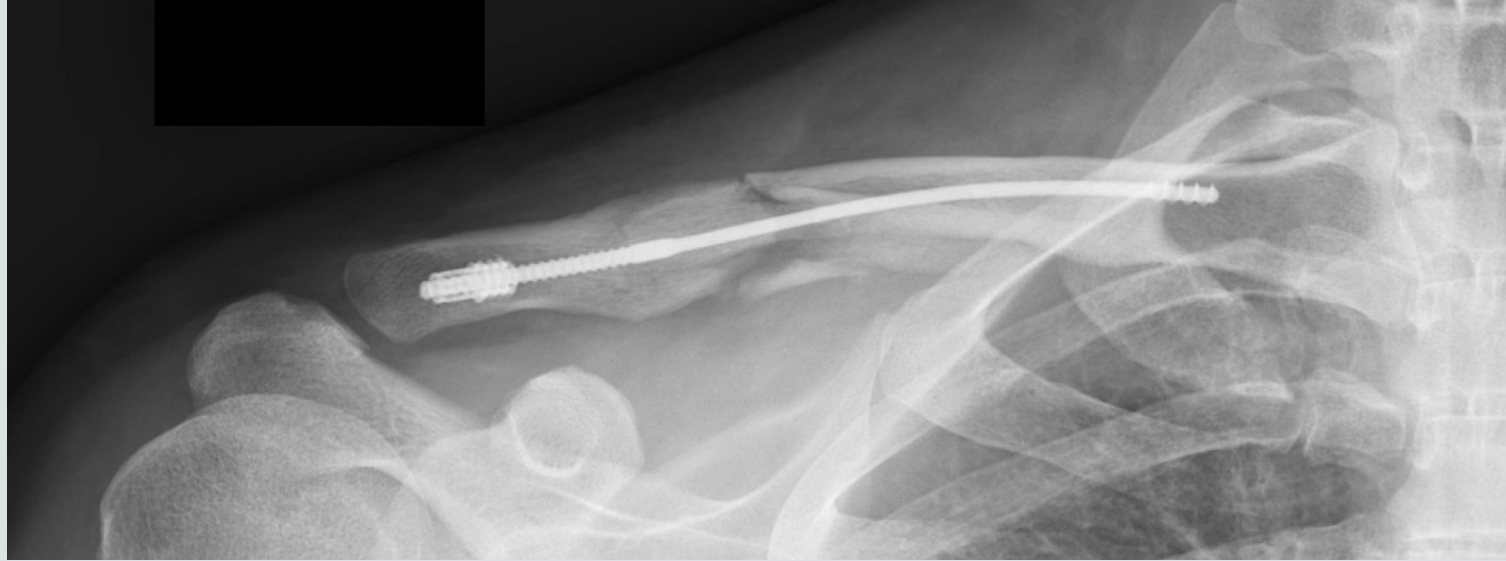

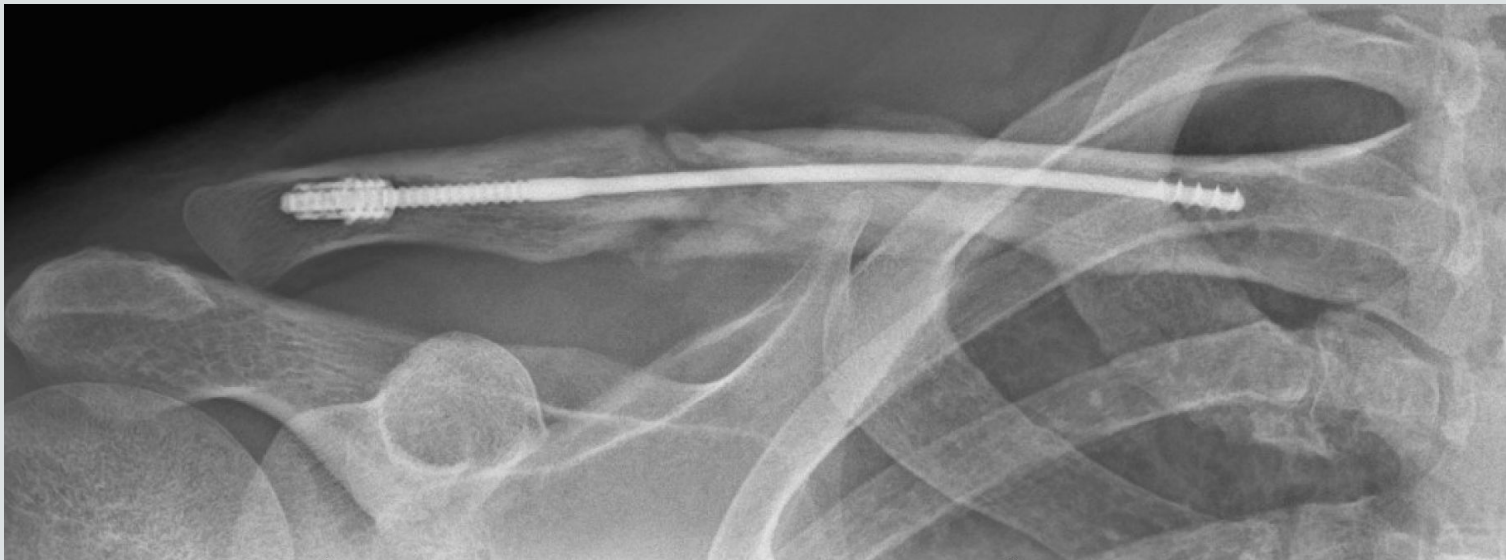

EXAMPLE COMMINUTED Z-TYPE





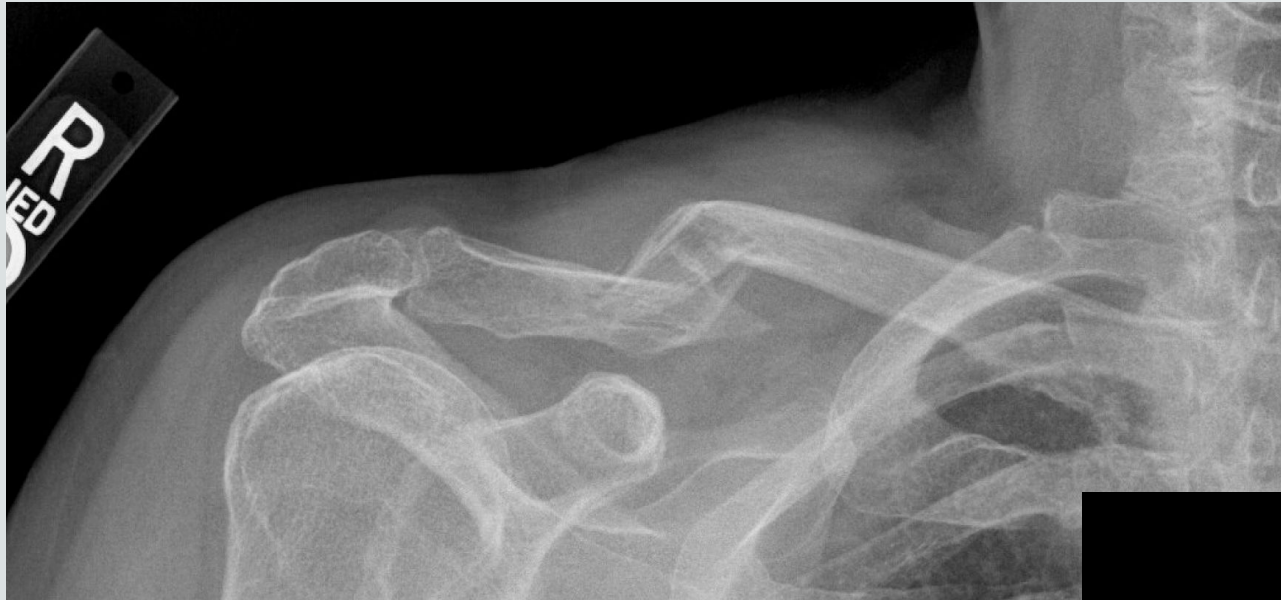

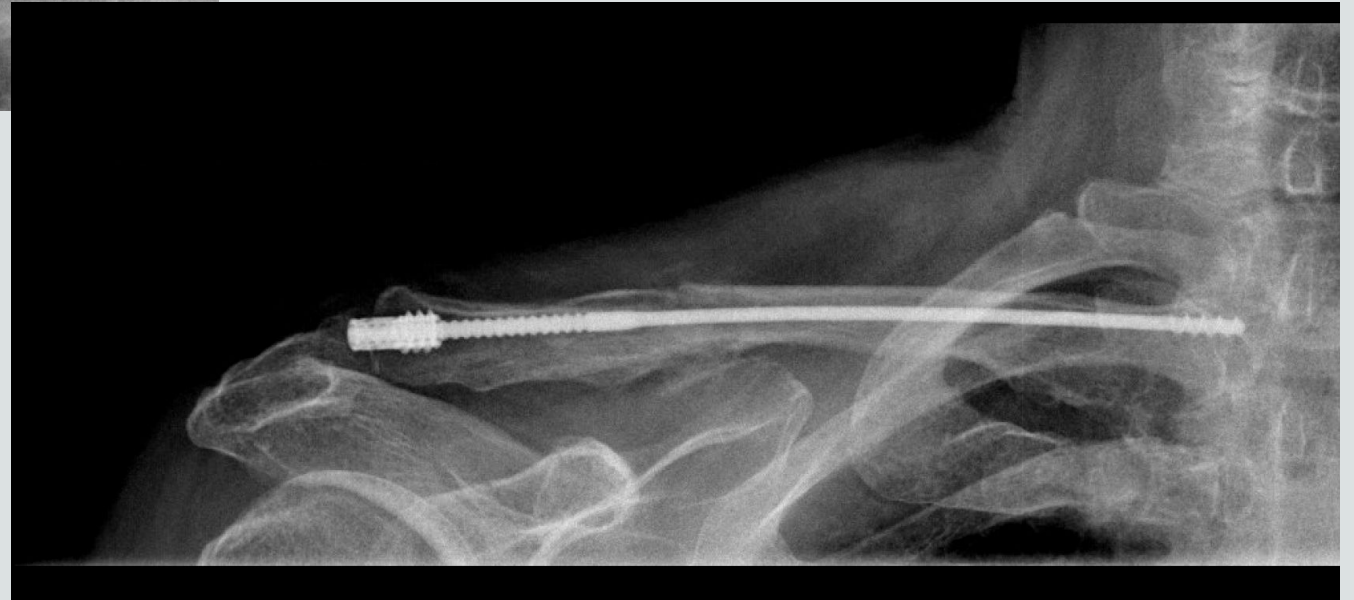

EXAMPLE

SIMPLE TRANSVERSE ADULT



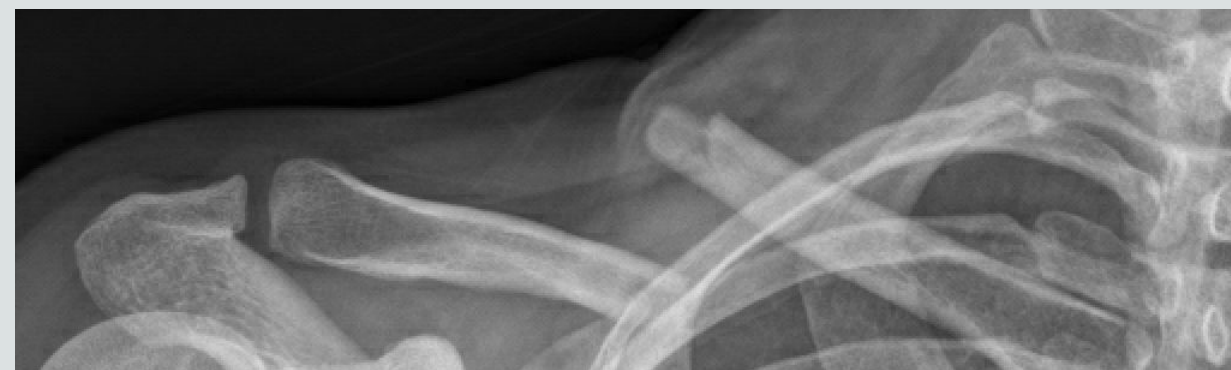

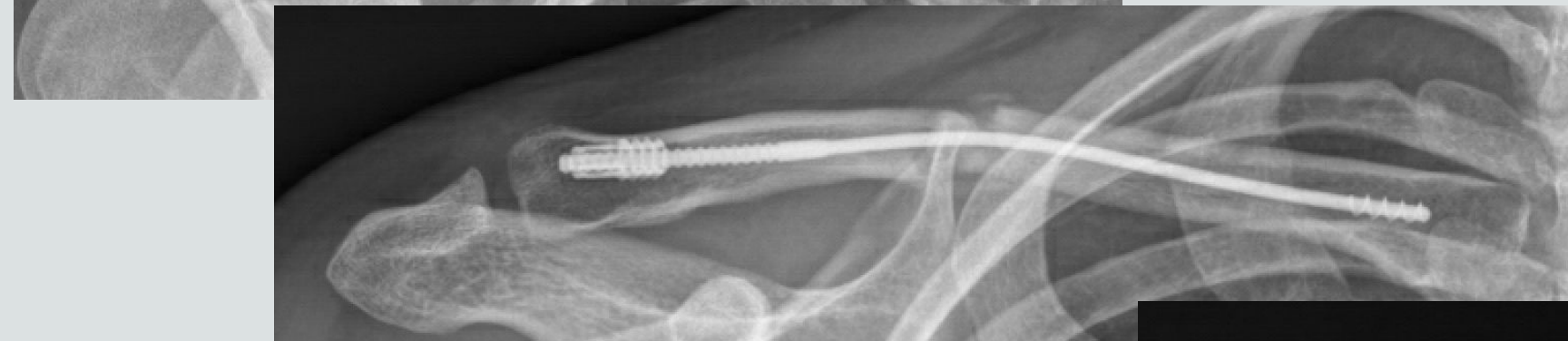

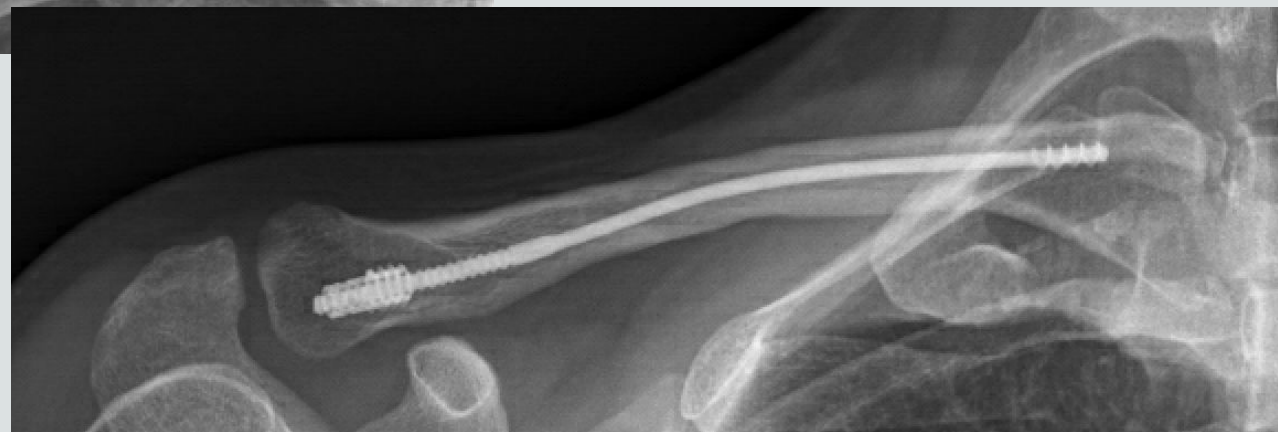

EXAMPLE COMMINUTED Z-TYPE





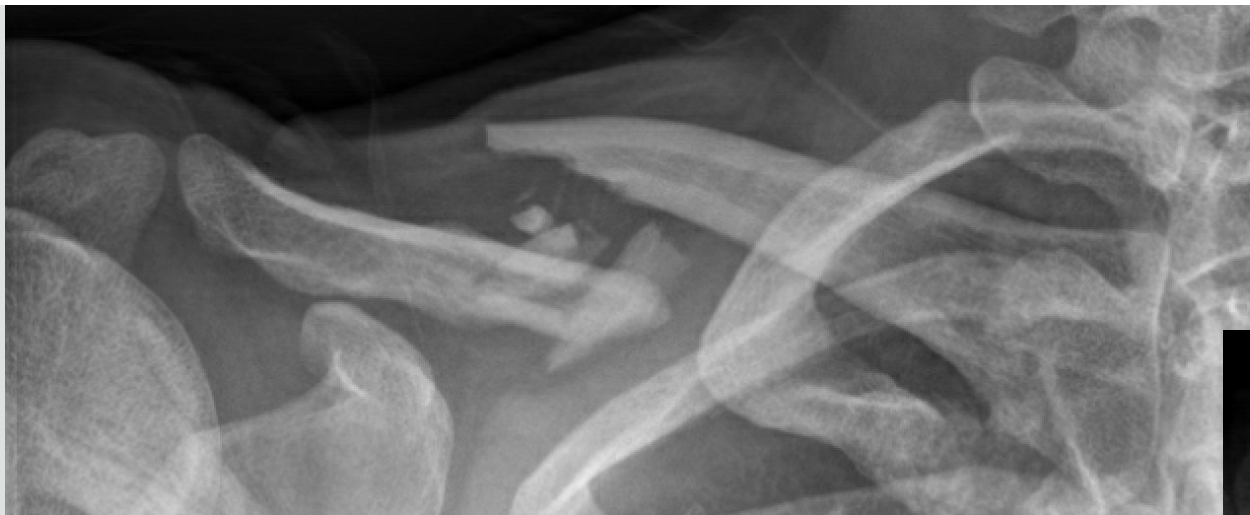

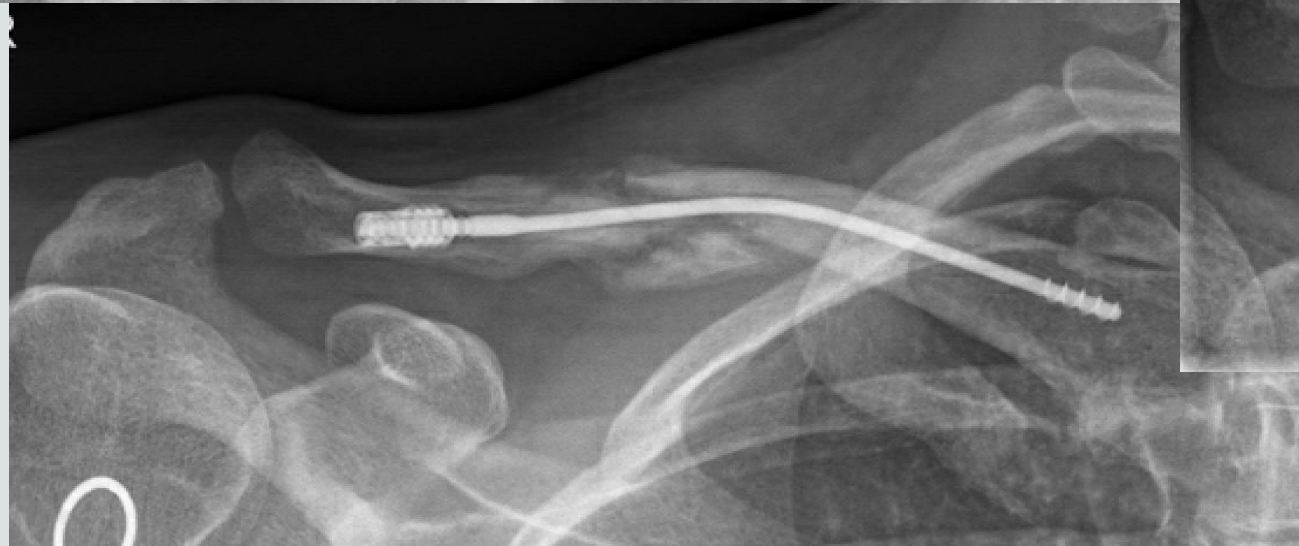

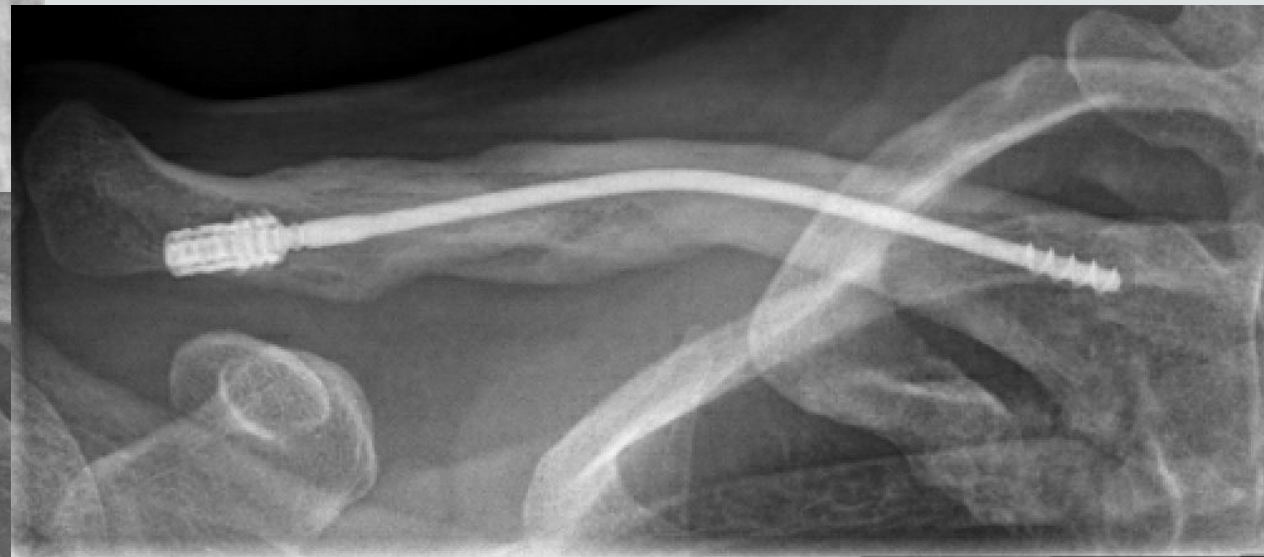

EXAMPLE

SHORT OBLIQUE SMALL BUTTERFLY FRAGMENT



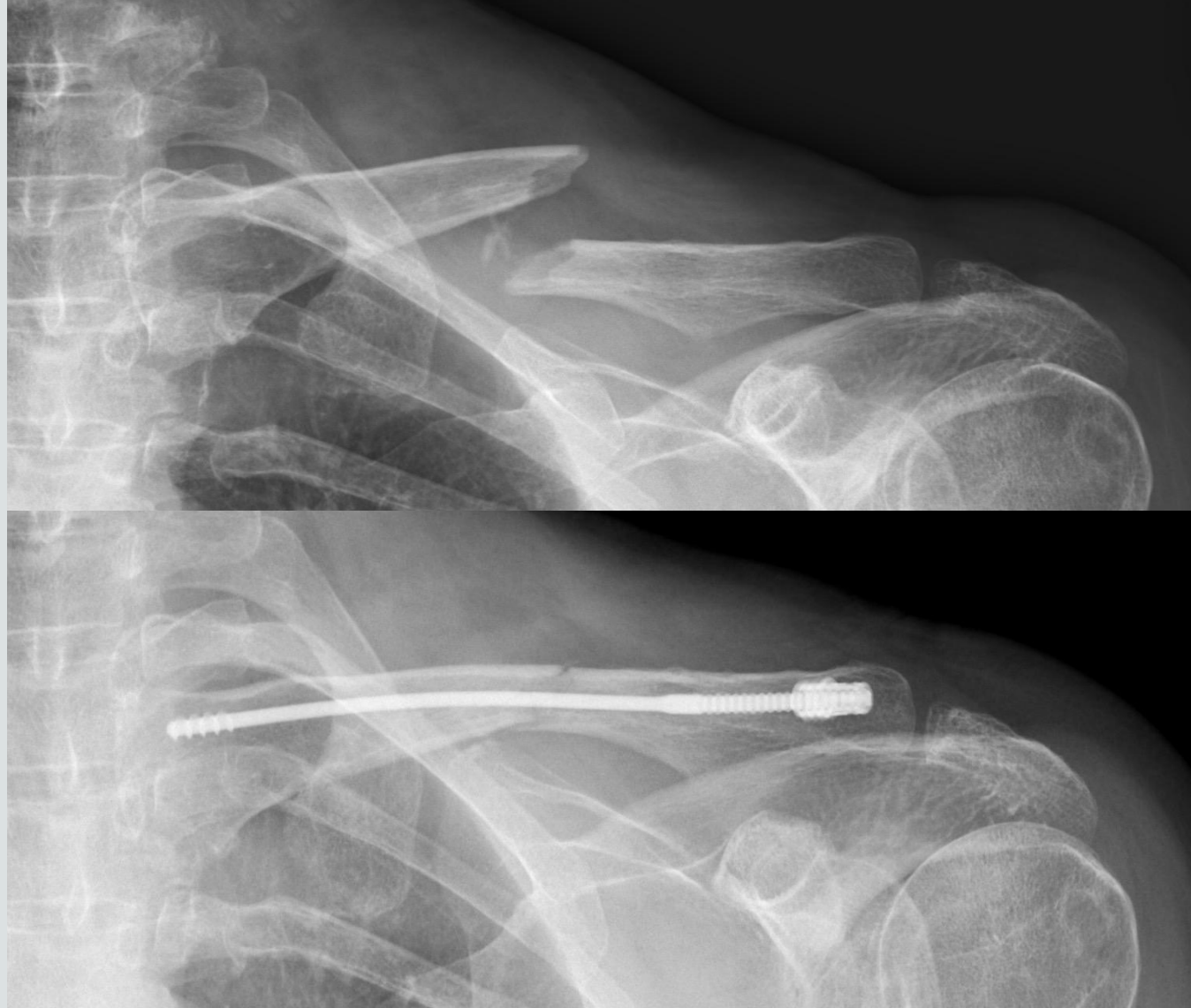

EXAMPLE COMMINUTED

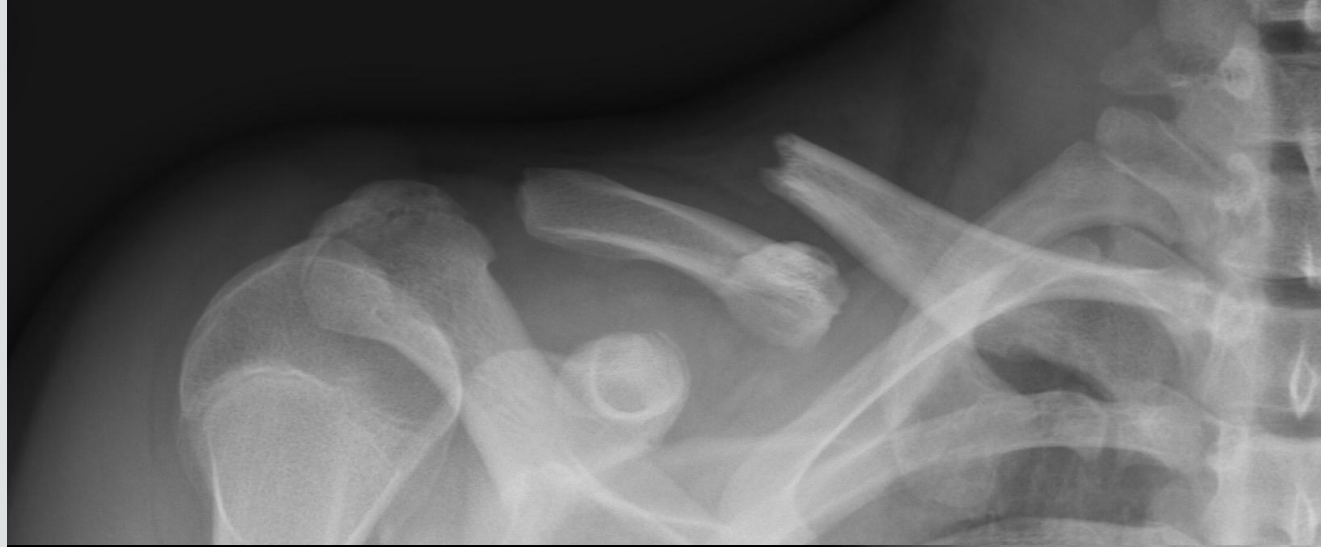

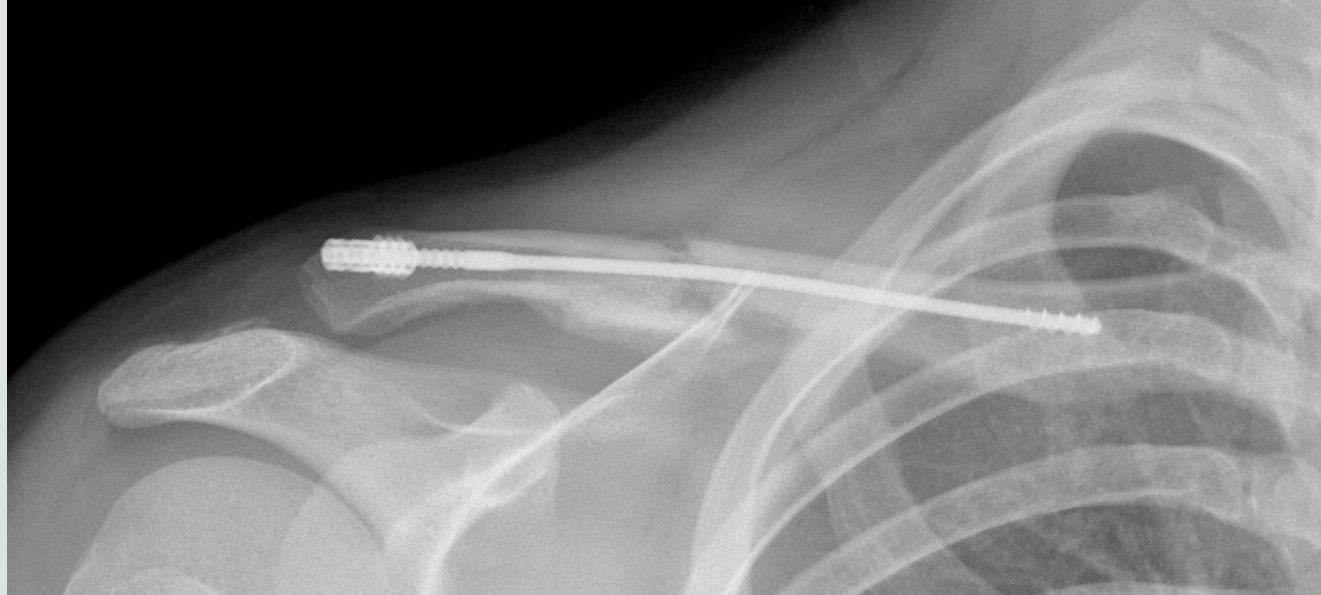

EXAMPLE COMMINUTED

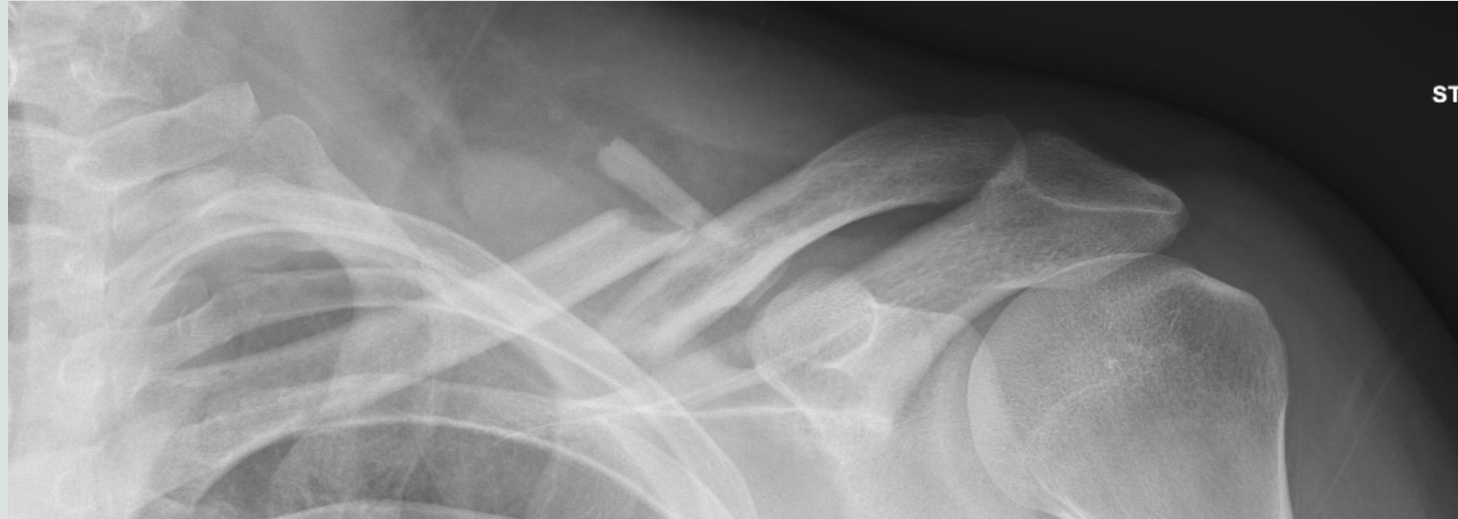

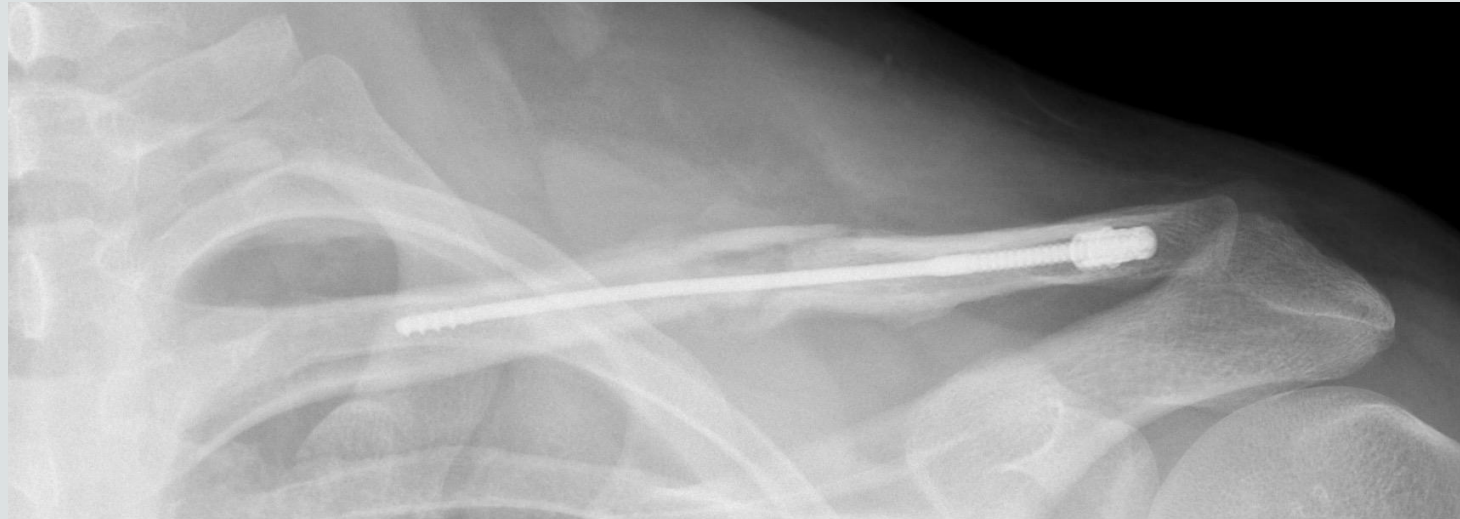

EXAMPLE

TRANSVERSE WITH LARGE BUTTERFLY FRAGMENT



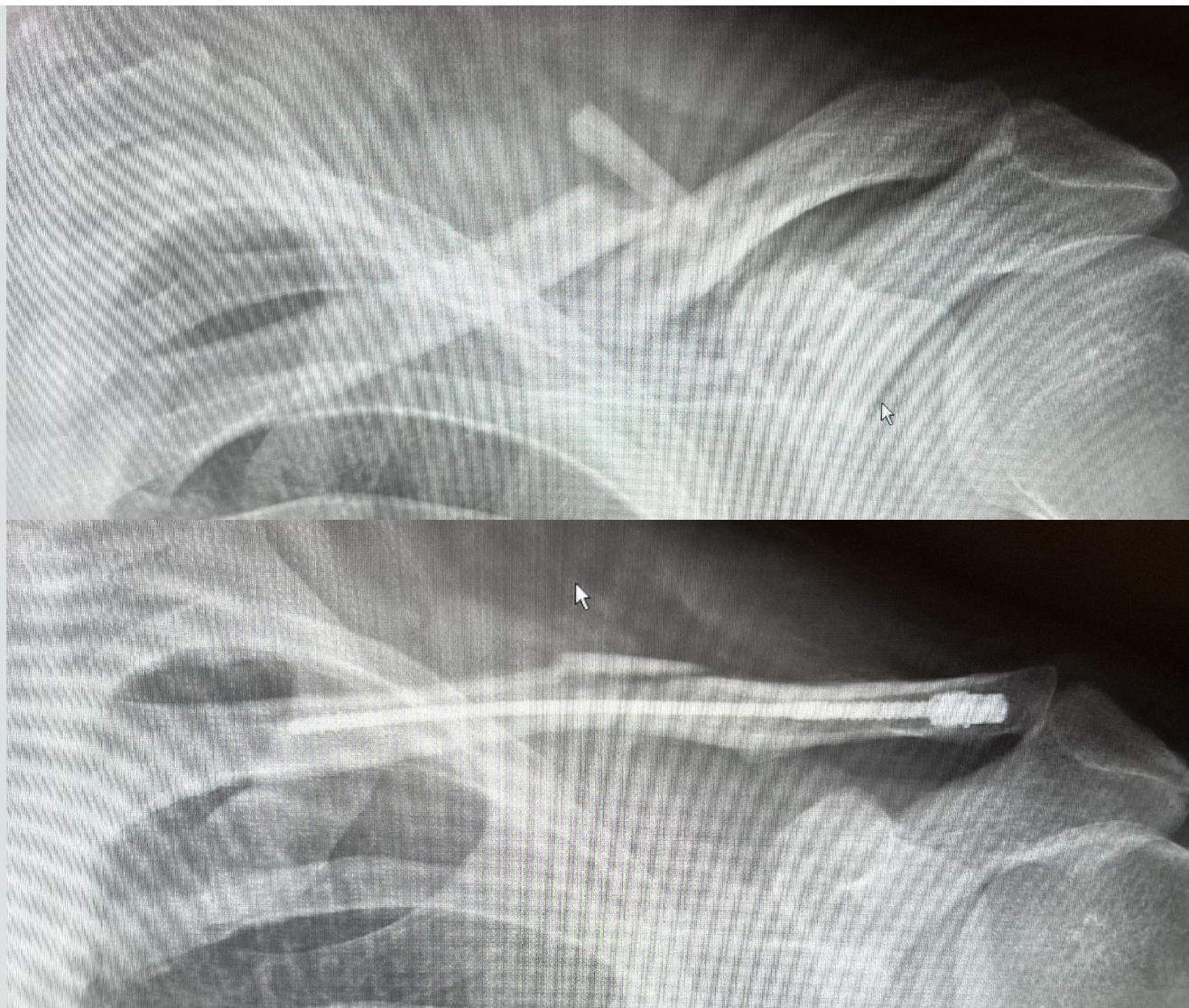

EXAMPLE INTRAOPERATIVE IMAGES



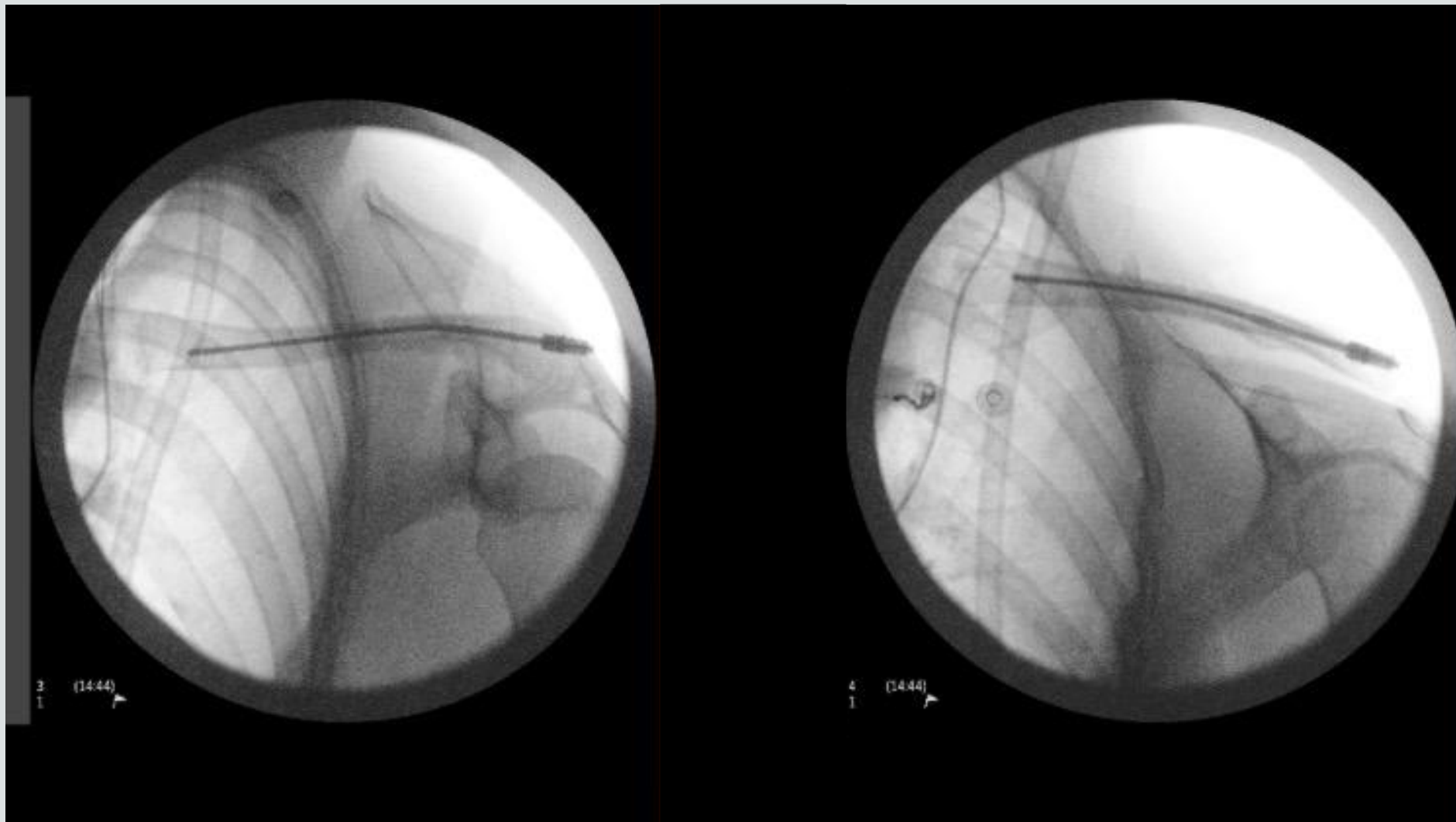

EXAMPLE INTRAOPERATIVE IMAGE

